

# Renal MR Angiography

Hani B. Marcos, M.D.

National Institutes of Health

Bethesda, MD







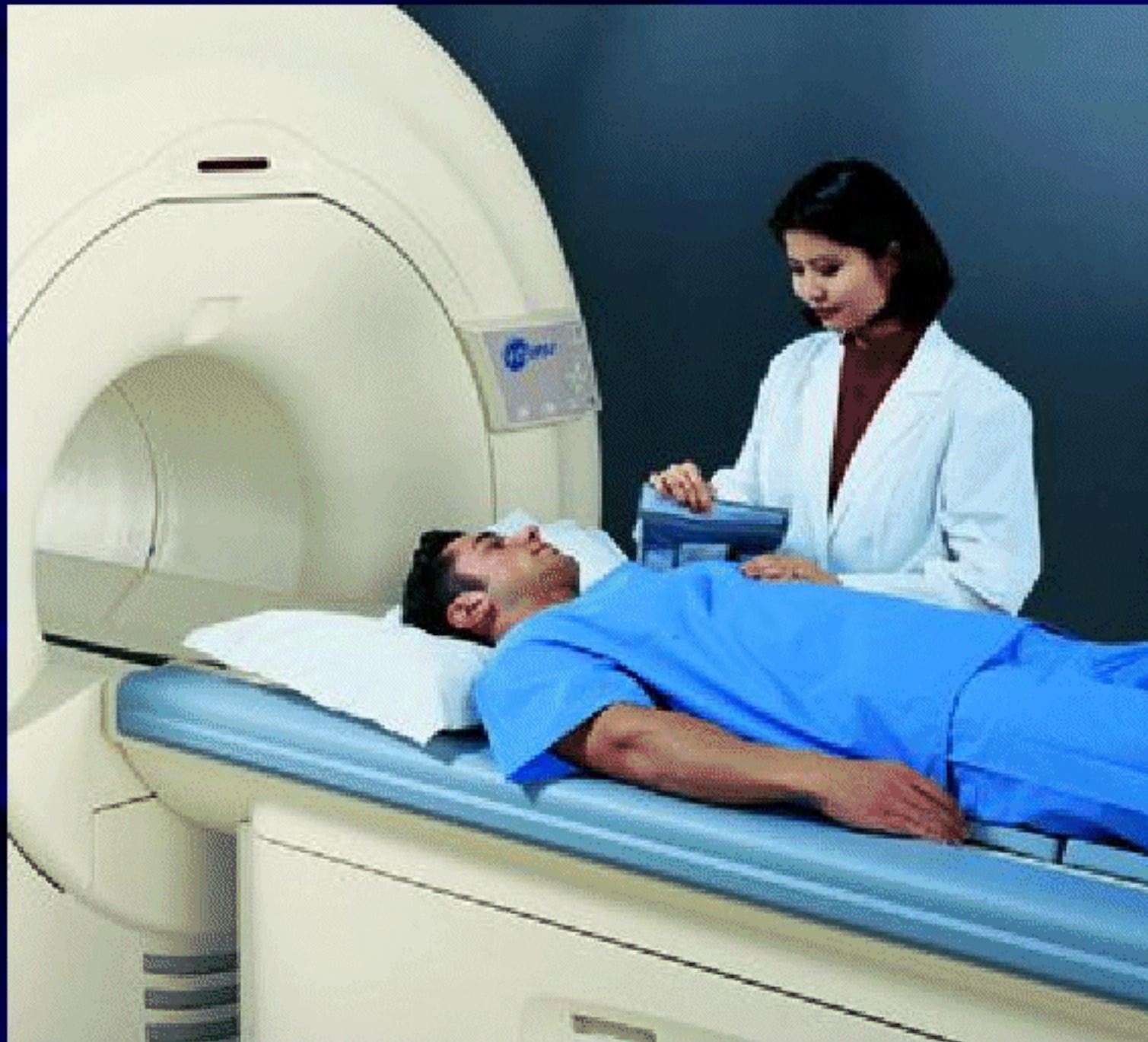

# Comparison With Conventional Angiography



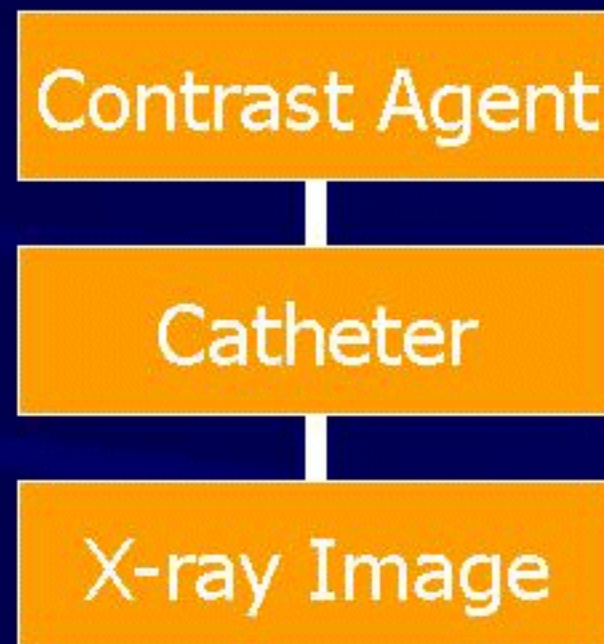

Conventional Angiography is performed by introducing an X-ray opaque contrast material into arteries via a catheter, and making an X-ray images of the contrast material.



# Conventional Angiography

- Disadvantages
  - Invasive technique
  - Catheter induced complications(e.g. infection, hematoma or bleeding)
  - Recovery period at least 4-6 hours
  - Renal damage
  - Stroke



# Renal MR Angiography

- The imaging technique used to identify vessels of the kidney
- Non-invasive, high resolution without arterial catheterization or nephrotoxicity
- Outpatient technique for evaluating renal vascular pathology
- Also offers a functional approach to the assessment of vascular disease



# How to Perform Renal MRA

- Renal MRA is performed in a 20-30 sec acquisition during breath holding in coronal plane after intravenous bolus injection of a contrast agent (gadolinium chelate) during the arterial phase, and venous or equilibrium phases
- Phase Contrast MRA employed as a part of the study to assess the hemodynamic and functional significance of the renal arterial stenosis



# The Basic Principles of Contrast-Enhanced MRA

The shortening of the T1 Relaxation time of the blood in the vessels relative to the surrounding tissue when a paramagnetic contrast agent (Gadolinium Chelates) is injected into the blood

T1 Relaxation  
Time

Relative to

Surrounding  
Tissue



# Renal MR Angiography Used in Assessing

- Renal artery stenosis in patients with high BP
- Preoperative mapping(e.g. renal revascularization, renal bypass grafts, repair of aortic aneurysm)
- Vascular involvement by renal tumors
- Potential renal donors and recipients
- Patients with allergy to iodinated contrast agent or difficult arterial access.
- Kidney/Pancreatic Transplant



# Advantages of Renal MRA

- Non-invasive technique
- Catheterization is not required
- No radiation exposure
- No risks of allergy or nephrotoxicity to contrast agent (iodine compounds)
- Can be performed +/- contrast material
- Can be an alternative **or** replacement for Conventional Angiography

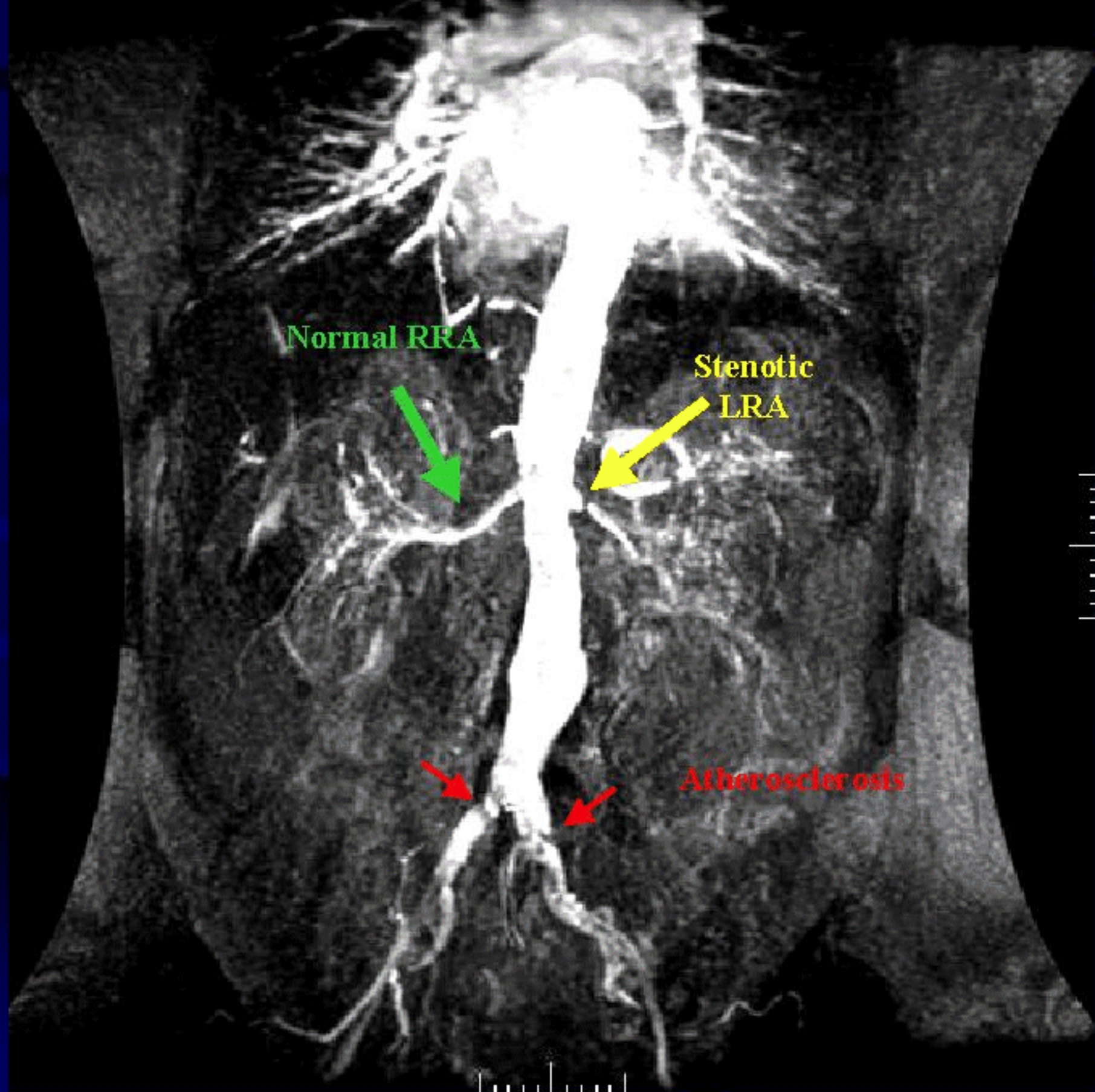

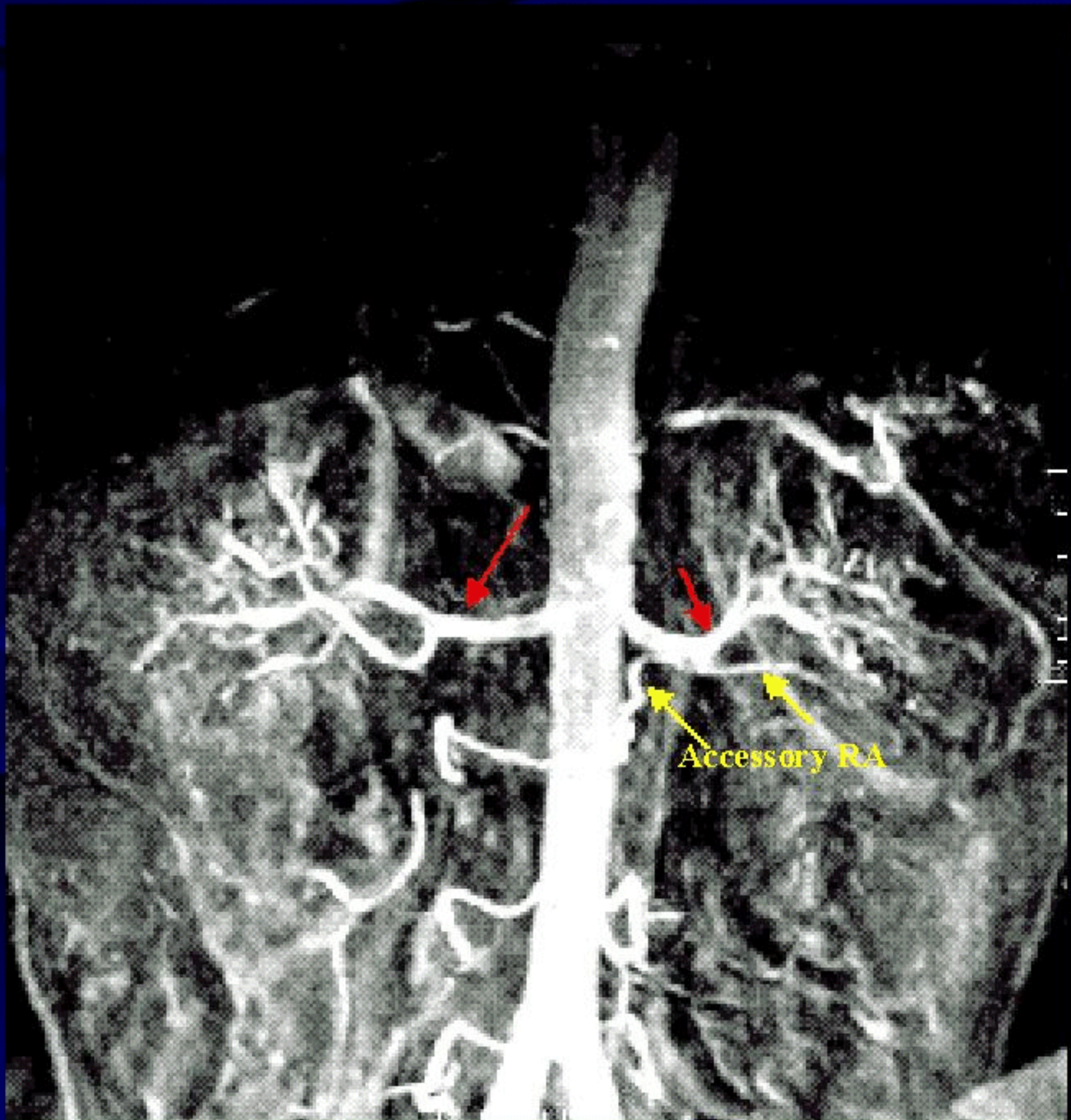

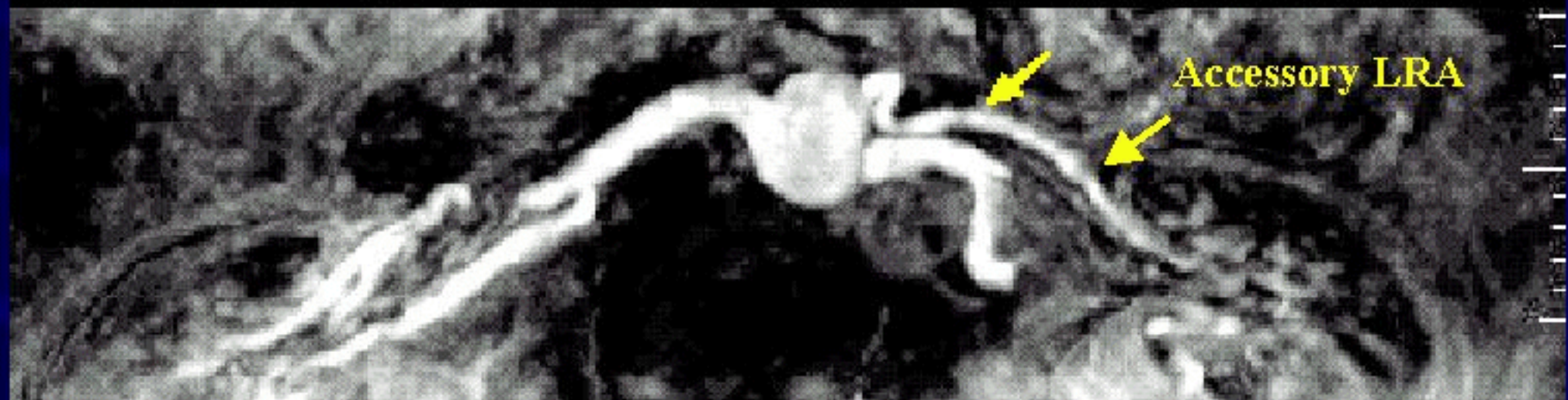

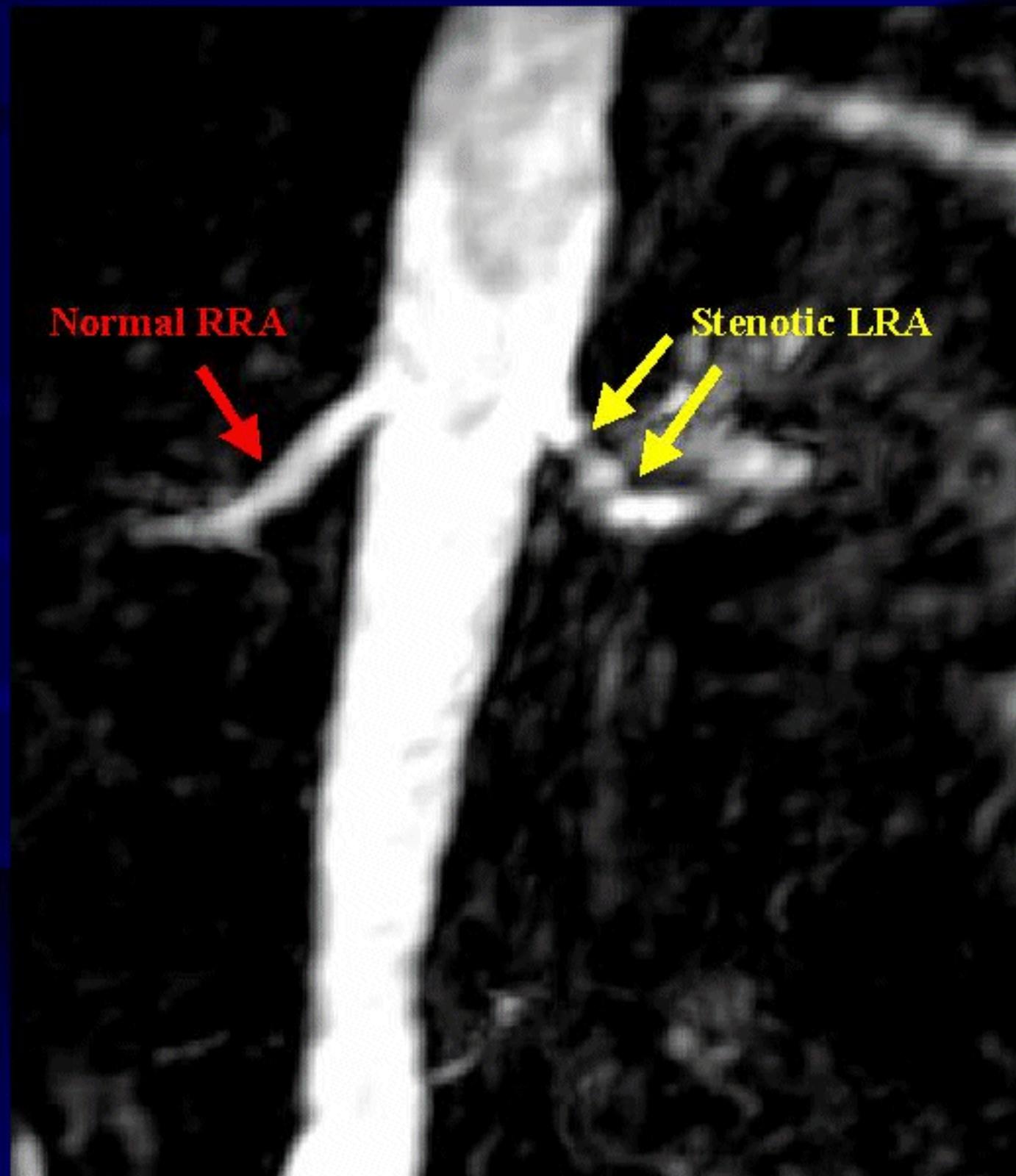

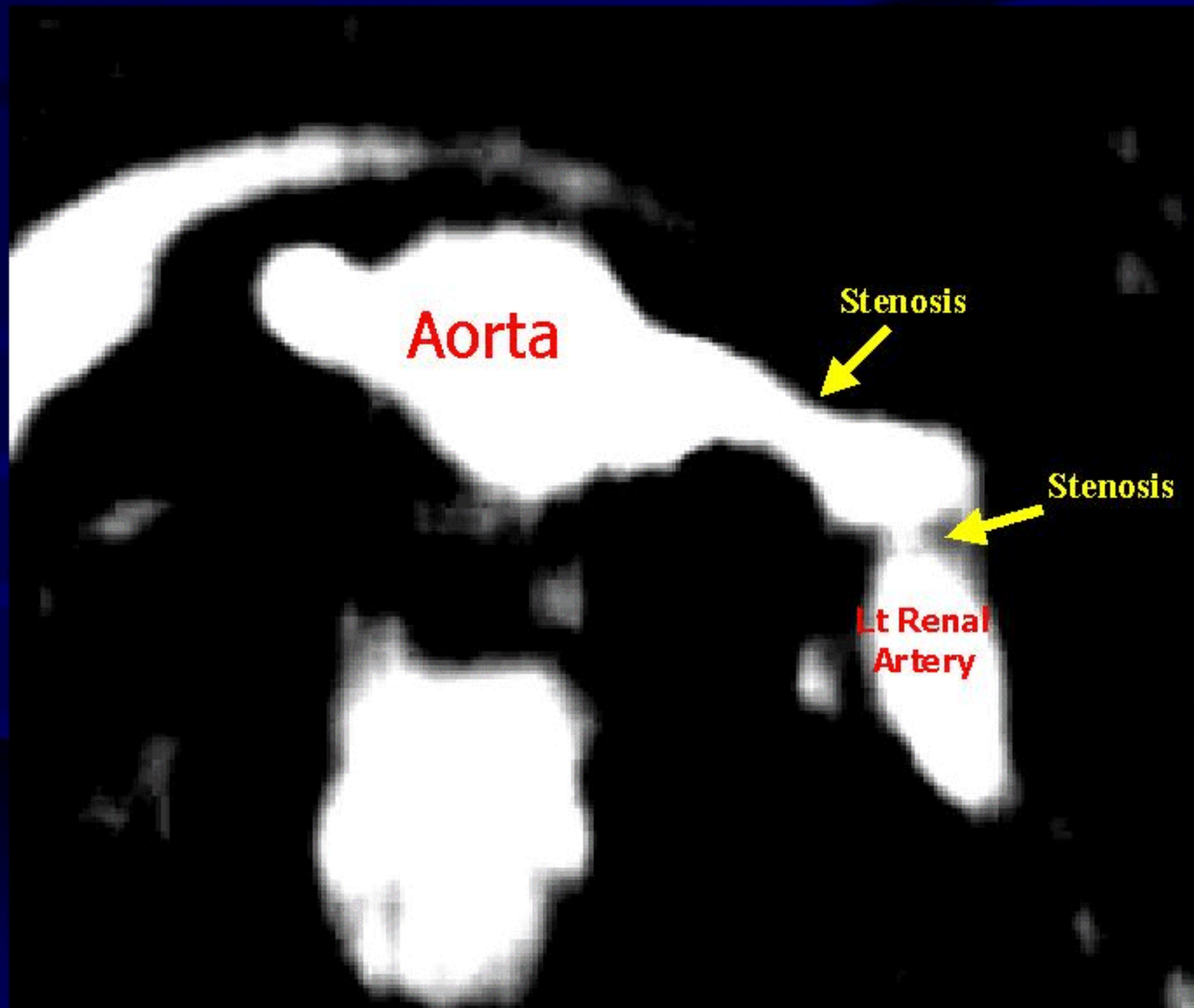

**Arterial Anastomosis  
of Pancreas**



**Arterial anastomosis  
of Kidney**









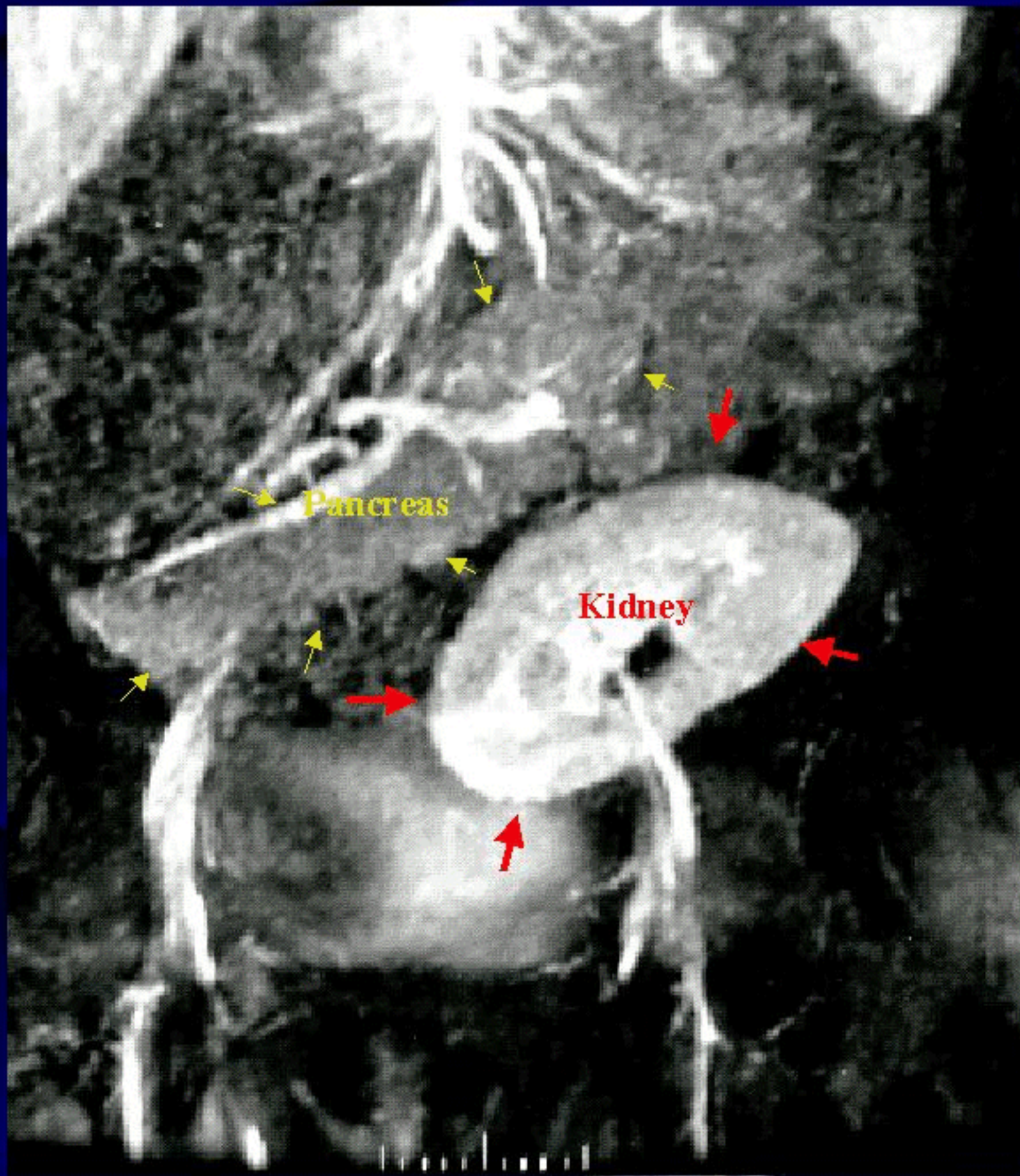

# Summary

- Effective non-invasive screening modality for assessing renal artery disease in patients with
  - hypertension
  - declining renal function
  - kidney transplant
- Efficient test for evaluation of potential renal donors